

CASE STUDY

106. Surviving The Odds: A Rare Case of Untreated Transposition Of The Great Arteries In Adulthood With Neurological Manifestations

Abstract: A 30-year-old male patient with a long history of cyanosis and neurological symptoms. The patient was born with Transposition of the Great Arteries (TGA) and had a long history of cyanosis and neurological symptoms. The patient was born with TGA and had a long history of cyanosis and neurological symptoms.

Background: Transposition of the Great Arteries (TGA) is a congenital heart defect where the two main arteries leaving the heart are switched. This results in oxygenated and deoxygenated blood mixing, leading to cyanosis. In some cases, TGA can be asymptomatic for many years, even into adulthood. However, it can lead to serious complications, including heart failure and stroke. This case report describes a rare case of untreated TGA in adulthood, with neurological manifestations.

The Case: A 30-year-old male patient with a long history of cyanosis and neurological symptoms. The patient was born with TGA and had a long history of cyanosis and neurological symptoms. The patient was born with TGA and had a long history of cyanosis and neurological symptoms.

The patient was born with cyanosis and had a long history of cyanosis and neurological symptoms. The patient was born with cyanosis and had a long history of cyanosis and neurological symptoms. The patient was born with cyanosis and had a long history of cyanosis and neurological symptoms.

The patient was born with cyanosis and had a long history of cyanosis and neurological symptoms. The patient was born with cyanosis and had a long history of cyanosis and neurological symptoms. The patient was born with cyanosis and had a long history of cyanosis and neurological symptoms.

The patient was born with cyanosis and had a long history of cyanosis and neurological symptoms. The patient was born with cyanosis and had a long history of cyanosis and neurological symptoms. The patient was born with cyanosis and had a long history of cyanosis and neurological symptoms.

The patient was born with cyanosis and had a long history of cyanosis and neurological symptoms. The patient was born with cyanosis and had a long history of cyanosis and neurological symptoms. The patient was born with cyanosis and had a long history of cyanosis and neurological symptoms.

The patient was born with cyanosis and had a long history of cyanosis and neurological symptoms. The patient was born with cyanosis and had a long history of cyanosis and neurological symptoms. The patient was born with cyanosis and had a long history of cyanosis and neurological symptoms.

Conclusion: This case report describes a rare case of untreated Transposition of the Great Arteries (TGA) in adulthood, with neurological manifestations. The patient was born with TGA and had a long history of cyanosis and neurological symptoms. The patient was born with TGA and had a long history of cyanosis and neurological symptoms.

Figure 1. Timeline of the patient's medical history.



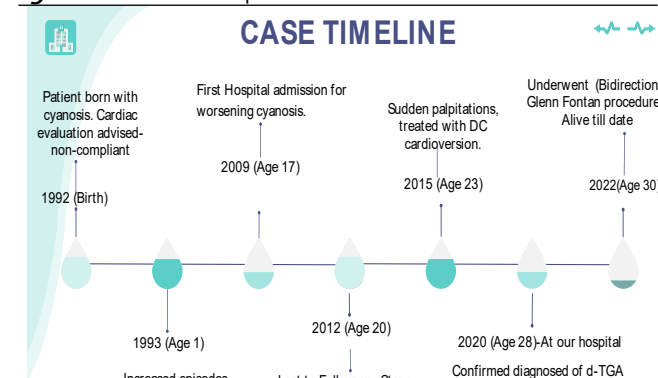

This work is licensed under a Creative Commons Attribution 4.0 International License.

ISSN 2076-6327

This journal is published by Pitt Open Library Publishing

Pitt Open Library Publishing